

AD-A155 645

SPONTANEOUS TRANSITIONAL CELL CARCINOMA IN THE URINARY
BLADDER OF A STRAIN 13 GUINEA PIG(U) ARMY MEDICAL
RESEARCH INST OF INFECTIOUS DISEASES FORT DETRICK MD
C J TRAHAN ET AL. MAY 85

1/1

UNCLASSIFIED

F/G 6/5

NL

END

FORM 1

DTIC



MICROCOPY RESOLUTION TEST CHART
NATIONAL BUREAU OF STANDARDS-1963-A

AD-A155 645

Spontaneous Transitional Cell Carcinoma in the
Urinary Bladder of a Strain 13 Guinea Pig

Creighton J. Trahan and William C. Mitchell

United States Army Medical Research Institute
of Infectious Diseases (USAMRIID)
Fort Detrick, Frederick, MD 21701-5011

Carcinoma of a Guinea Pig Bladder

DTIC
ELECTE
JUN 19 1985
S B D

The animal described in this report was procured, maintained and used in accordance with the Animal Welfare Act and the "Guide for the Care and Use of Laboratory Animals" as promulgated by the Committee on Revision of the Guide for Laboratory Animal Facilities and Care, Institute of Laboratory Animal Resources, National Research Council. USAMRIID is fully accredited by the American Association for Accreditation of Laboratory Animal Care.

The views of the authors do not purport to reflect the positions of the Department of the Army or the Department of Defense.

DISTRIBUTION STATEMENT A

Approved for public release
Distribution Unlimited

85 5 29 02 8

DTIC FILE COPY

REPORT DOCUMENTATION PAGE		READ INSTRUCTIONS BEFORE COMPLETING FORM
1. REPORT NUMBER	2. GOVT ACCESSION NO.	3. RECIPIENT'S CATALOG NUMBER
4. TITLE (and Subtitle) SPONTANEOUS TRANSITIONAL CELL CARCINOMA IN THE URINARY BLADDER OF A STRAIN 13 GUINEA PIG		5. TYPE OF REPORT & PERIOD COVERED Case Report
		6. PERFORMING ORG. REPORT NUMBER
7. AUTHOR(s) Creighton J. Trahan and William C. Mitchell		8. CONTRACT OR GRANT NUMBER(s)
9. PERFORMING ORGANIZATION NAME AND ADDRESS SGRD-UIR Animal Resources Division, USAMRIID Ft. Detrick, MD 21701-5011		10. PROGRAM ELEMENT, PROJECT, TASK AREA & WORK UNIT NUMBERS TSP-24
11. CONTROLLING OFFICE NAME AND ADDRESS Commander USAMRIID Ft. Detrick, MD 21701-5011		12. REPORT DATE May 85
		13. NUMBER OF PAGES 12
14. MONITORING AGENCY NAME & ADDRESS (if different from Controlling Office)		15. SECURITY CLASS. (of this report) Not Classified
		15a. DECLASSIFICATION/DOWNGRADING SCHEDULE
16. DISTRIBUTION STATEMENT (of this Report) Approved for public release; distribution unlimited.		
17. DISTRIBUTION STATEMENT (of the abstract entered in Block 20, if different from Report)		
18. SUPPLEMENTARY NOTES To be published in "Laboratory Animal Science."		
19. KEY WORDS (Continue on reverse side if necessary and identify by block number) guinea pig transitional cell carcinoma tumors urinary bladder neoplasm spontaneous		
20. ABSTRACT (Continue on reverse side if necessary and identify by block number) Spontaneous tumors in guinea pigs are very rare. To date, only 318 cases have been reported. This report describes the clinical pathology, gross pathology, and light microscopy histopathology of a spontaneous transitional cell carcinoma in the urinary bladder of a male Strain 13 guinea pig.		

Despite extensive use of the guinea pig (Cavia porcellus) as an experimental animal, there exists a paucity of reports of spontaneous tumors in this species (1-9). The most recent review of the literature (10), conducted in 1960, brought the total number of reported spontaneous neoplasms in guinea pigs to 138. Subsequent publications (3-6, 11-19) now indicate that there are 318 reported cases of spontaneous tumors in the guinea pig. This report describes a case of transitional cell carcinoma of the urinary bladder of a guinea pig.

Author	
Editor	
Reviewer	
Justification	
By	
Distribution/	
Availability Codes	
Dist	Avail and/or Special
A-1	



Case Report

A group of 20 male Strain 13 guinea pigs was received at our facility from Veterinary Resources Branch/National Institutes of Health (VRB/NIH) on March 30, 1983. The animals, selected from NIH's production colony, were part of a shipment of "proven breeders" destined for integration into USAMRIID's Strain 13 breeding colony.

The entire lot was quarantined for two weeks, vaccinated with a Bordetella bronchiseptica bacterin (20), then released and dispersed into the breeding colony. During morning rounds on February 8, 1984, one of these guinea pigs, No. 138, was noted to be emaciated and slightly weakened. The animal was anesthetized^{1,2} and blood was drawn for complete blood cell count, differential white cell count, and serum chemistries. Because of the poor physical state of the animal at this time, it was sacrificed³ and submitted for a complete diagnostic necropsy.

Results

Clinical Pathology: The complete blood cell count³ revealed a leukopenia ($5.8 \times 10^3/\text{mm}^3$), eosinopenia ($0.0 \times 10^3/\text{mm}^3$), and a slight neutrophilia ($4.7 \times 10^3/\text{mm}^3$). Serum chemistries⁴ revealed elevated glucose (156 mg/dl), BUN (128 mg/dl), aspartate amino transferase (AST) (178 IU/l), phosphorus (8.85 mg/dl), cholesterol (69 mg/dl), and triglycerides (238 mg/dl).

Gross Pathology: A single, roughly round, 2-cm diameter, papillary tumor protruded into the lumen of the urinary bladder, completely filling the collapsed bladder. The mass was attached to the ventrolateral mucosa by a fine, narrowly-based fibrous stalk, 0.75-cm long. The bladder contained no urine, and there was no evidence of urinary obstruction.

Light Microscopy: The tumor was covered by a uniform layer of transitional stratified epithelium which had multifocal areas of ulceration and necrosis. The mass was composed of variably-sized lobules of cells, usually further subdivided into smaller, often coalescing sublobules. Separating the lobules was a variable amount of highly vascular stroma which ranged from solidly cellular to extremely loose. Abundant loose stroma frequently abutted the urothelium. Within the sublobules, the cells were arranged in a wide variety of patterns including solid sheets, bundles and streams, and faint whirls and islands. Within the stroma, and also within the stalk, were similar cells arranged in small islands, nests, cords, and ribbons.

The cell shape varied from spindled, to oval, to round (Figure 1). Cell borders were usually indistinct. The cell types seen were a combination of the small cell variant, the clear cell variant, and the spindle cell variant (21). The small cells were densely packed and had scant, pale, basophilic cytoplasm with small hyperchromatic nuclei. The clear cells were round to

oval, and had large amounts of pale, basophilic granular cytoplasm with pale, basophilic vesicular nuclei. The spindled cells had lesser amounts of pale, basophilic cytoplasm than the clear cells, but more than the small cells. The spindled cells had darker, more granular, more variable chromatin patterns within the nuclei than the other two cell types. Up to four cells/high powered field exhibited mitosis, with bizarre forms frequently present. The nucleus to cytoplasm ratio, which varied with the cell type, was from 3:1 to 1:3.

Within the tumor were multiple, randomly scattered, variably sized foci (30 μ to 1 cm) of necrosis and hemorrhage. The overall histologic features of this neoplasm were diagnostic of transitional cell carcinoma as described in standard veterinary pathology texts.

Bilateral renal lesions included moderate, multifocal chronic interstitial nephritis with moderate, multifocal, chronic glomerulonephritis affecting approximately 75% of the nephrons. Minimal, multifocal nephrocalcinosis was also noted. Liver tissue sections examined revealed mild, multifocal, acute to subacute necrotizing hepatitis. The pancreas had diffuse, moderate, fatty infiltration of approximately 50% of the acinar tissue.

Discussion

Spontaneous tumors of the lower urinary tract of domestic animals are rare, with the exception of cattle raised where bracken fern (Pteridium aquilinum) is indigenous. The urinary bladder neoplasms in these cases are associated with a syndrome known as chronic enzootic haematuria (21). Studies have shown that bracken fern is a potent inducer of bladder cancer in both domestic and laboratory animal species (22-24). In the canine population, primary urinary bladder tumors account for less than 1% of all canine neoplasms. In the feline, the extremely low incidence of bladder tumors observed may well be due to a difference in metabolic pathways used for the processing of certain amino acids, with a resultant low level of orthoaminophenol metabolites in the urine. The occurrence of bladder tumors is also very infrequent in the equine, ovine, and porcine species (21).

In the commonly used laboratory animal species, spontaneous primary neoplasms of the lower urinary tract are also infrequent. In mice, these tumors are extremely rare, with no inbred strain having been developed which has a high incidence of spontaneous bladder cancer (25). In the rat, primary tumors of the urinary bladder are generally uncommon except for the BN/BiRij strain, which is reported to have a relatively high incidence of ureter and urinary bladder tumors (26). In nonhuman primates, urinary bladder tumors have been induced with 2-nitronaphthalene and related chemicals used in the dye industry, as well as with percutaneous infection with cercaria of Schistosoma haematobium. Overall incidence of spontaneous urinary bladder neoplasia in nonhuman primates remains very low (1). In the laboratory rabbit, and Syrian and Chinese hamster, tumors of the lower urinary tract are extremely rare (1, 27-28).

The guinea pig appears to be refractory to induction of bladder neoplasia with certain known carcinogens (22). This lack of susceptibility may be due to a metabolic difference in aromatic amine acetylation-deacetylation reactions when compared to other species (22, 29). Only five spontaneous tumors of the lower urinary tract of guinea pigs have been reported (14,15). Of these, two were described as transitional cell carcinomas of the urinary bladder.

The leukopenia, due to lymphopenia and eosinopenia, observed in this guinea pig was most likely due to systemic stress induced by the transitional cell carcinoma, and by the renal and hepatic lesions. The slight neutrophilia could be classified as the noninflammatory type, usually associated with the endogenous release of adrenocorticosteroids in diseases such as bone fracture, intoxications, and neoplasia (30). The hyperglycemia observed could be attributed to elevation of adrenocorticosteroids commonly seen in moribund animals. Elevations in serum BUN, phosphorus, cholesterol, and triglycerides are commonly associated with chronic renal disease. The cachexia and ensuing state of protein catabolism, as well as the necrotizing hepatitis, are the most probable causes of the increased level of serum AST.

References

1. Squire R A, Goodman D G, Valerio, M G, et al. Tumors. In Benirschke K, Garner F M, and Jones T C, eds, Pathology of Laboratory Animals, Vol 2. Springer-Verlag, NY, 1978;1160-72.
2. Blumenthal H T, Rogers J B. Spontaneous and induced tumors in the guinea pig. In Ribelin W E and McCoy J R, eds, The Pathology of Laboratory Animals. Charles C. Thomas, Springfield, IL, 1965;183-209.
3. Kitchen D N, Carlton W W, Bickford A A. A report of fourteen spontaneous tumors of the guinea pig. Lab Anim Sci 1975;25:92-102.
4. Vink H H. Ovarian teratomas in guinea pigs: a report of ten cases. J Pathol 1970;102:180-82.
5. McConnell R F, Ediger R D. Benign mesenchymoma of the heart in the guinea pig. A report of four cases. Path Vet 1968;5:97-101.
6. Jain S K, Singh D K, Rao U R K. Granulosa cell tumour in a guinea pig. Indian Vet J 1970;47:563-5.
7. Lipschutz A, Iglesias R, Rojas G, et al. Spontaneous tumorigenesis in aged guinea-pigs. Br J Cancer 1959;13:486-96.
8. Papanicolaou G N, Olcott C T. Studies of spontaneous tumors in guinea pigs. Arch Path 1942;34:218-28.
9. Warren S, Gates O. Spontaneous and induced tumors of the guinea pig. Cancer Res 1941;1:65-8.
10. Rogers J B, Blumenthal H T. Studies of guinea pig tumors: report of fourteen spontaneous guinea pig tumors with a review of the literature. Cancer Res 1960;20:191-202.
11. Blumenthal H T, Rogers J B. Spontaneous and induced tumors in the guinea pig with special reference to the factor of age. Prog Exp Tumor Res 1967;9:261-85.

12. Ediger R D, Rabstein M M. Spontaneous leukemia in a Hartley strain guinea pig. J Am Vet Med Assoc 1968;153:954-6.
13. Ediger R D, Dill G S Jr, Kovatch R M. Trichofolliculoma of the guinea pig. J Natl Cancer Inst 1971;46:517-23.
14. Ediger R D, Kovatch R M. Spontaneous tumors in the Dunkin-Hartley guinea pig. J Natl Cancer Inst 1976;56:293-4.
15. Manning P J Neoplastic diseases. In Wagner J E and Manning PJ, eds, The Biology of the Guinea Pig. Academic Press, New York, NY, 1976;211-25.
16. Andrews E J, Shively J N. Intracisternal virus-like particles in two guinea pig mammary adenocarcinomas. Lab Anim Sci 1976;26:607-9.
17. Yoshida A, Iqbal Z M, Epstein S S. Spontaneous pancreatic islet cell tumours in guinea pigs. J Comp Path 1979;89:471-80.
18. Hong C C. Spontaneous papillary cystadenocarcinoma of the ovary in Dunkin-Hartley guineapigs. Lab Anim 1980;14:39-40.
19. Pearson J W, Knutsen G L, Brandhorst J S, et al. Biologic and morphologic characteristics of a spontaneous transplantable mammary carcinoma in the guinea pig. J Biol Resp Modif 1982;1:187-98.
20. Ganaway J R, Allen A M, McPherson C W. Prevention of acute Bordetella bronchiseptica pneumonia in a guinea pig colony. Lab Anim Care 1965;15:156-62.
21. Koss L G. Papillary carcinomas with significant cytologic abnormalities. In Tumors of the Urinary Bladder, Atlas of Tumor Pathology, 2nd Series, Fascicle II, AFIP, Washington, DC, 1975;29-33.
22. Pamukcu A M. International historical classification of tumors of domestic animals. IV. Tumours of the urinary bladder. Bull Wld Hlth Org 1974;50:43-52.

23. Bryan G T. The pathogenesis of experimental bladder cancer. Canc Res 1977;37:2813-16.
24. Ushijima J, Matsukawa K, Yuasa A, et al. Toxicities of bracken fern in guinea pigs. Jpn J Vet Sci 1983;45:593-602.
25. Pamukcu A M, Price J M, Bryan G T. Naturally occurring and bracken-fern induced bovine urinary bladder tumors. Vet Pathol 1976;13:110-12.
26. Cohen S M, Friedell G H. Neoplasms of the urinary system. In Foster H L, Small J D, and Fox J G, eds, The Mouse in Biomedical Research, Vol IV, Experimental Biology and Oncology. Academic Press, New York, NY 1982;439-63.
27. Altman, N H, Goodman D G. Neoplastic diseases. In Baker H J, Lindsey R J, and Weisbroth S H, eds, The Laboratory Rat, Vol I, Biology and Diseases. Academic Press, New York, NY 1979;355-8.
28. Van Hoosier G L, Ladiges W C. Biology and diseases of hamsters. In Fox J G, Cohen B J, and Loew F M, eds. Laboratory Animal Medicine. Academic Press, New York, NY 1984;138-9,143,230-231.
29. Harkness J E, Wagner J E. Specific diseases and conditions. In The Biology and Medicine of Rabbits and Rodents, 2nd ed. Lea & Febiger, Philadelphia, PA, 1983;143-4.
30. Lower G M Jr, Nilsson T, Bryan G T. N-acetyltransferase phenotype of patients with "spontaneous" urinary bladder cancer. Proc Am Assoc Canc Res 1976;17:203.
31. Duncan J R, Prasse K W. A syllabus of veterinary clinical pathology. Department of Veterinary Pathology, College of Veterinary Medicine, University of Georgia 1973;88-9.

Footnotes

- ¹ Vetalar®, Parke Davis, Morris Plains, NJ.
- ² Rompun®, Haver-Lockhart, Shawnee, KS.
- ³ T-61®, National Lab. Corp., Somerville, NJ.
- ⁴ Coulter® MHR, Coulter Electronics, Inc., Hialeah, FL.
- ⁵ Cobas-Bio®, Roche Analytical, Nutley, NJ.

Figure 1 Transitional cell carcinoma of urinary bladder. Cellular variation demonstrated by clear cell variant (large white arrow), small cell variant (white arrowhead), and oval or spindle cell variant (large black arrow). All cell types are arranged in a solid sheet. Hematoxylin and eosin. Line = 50 μ .



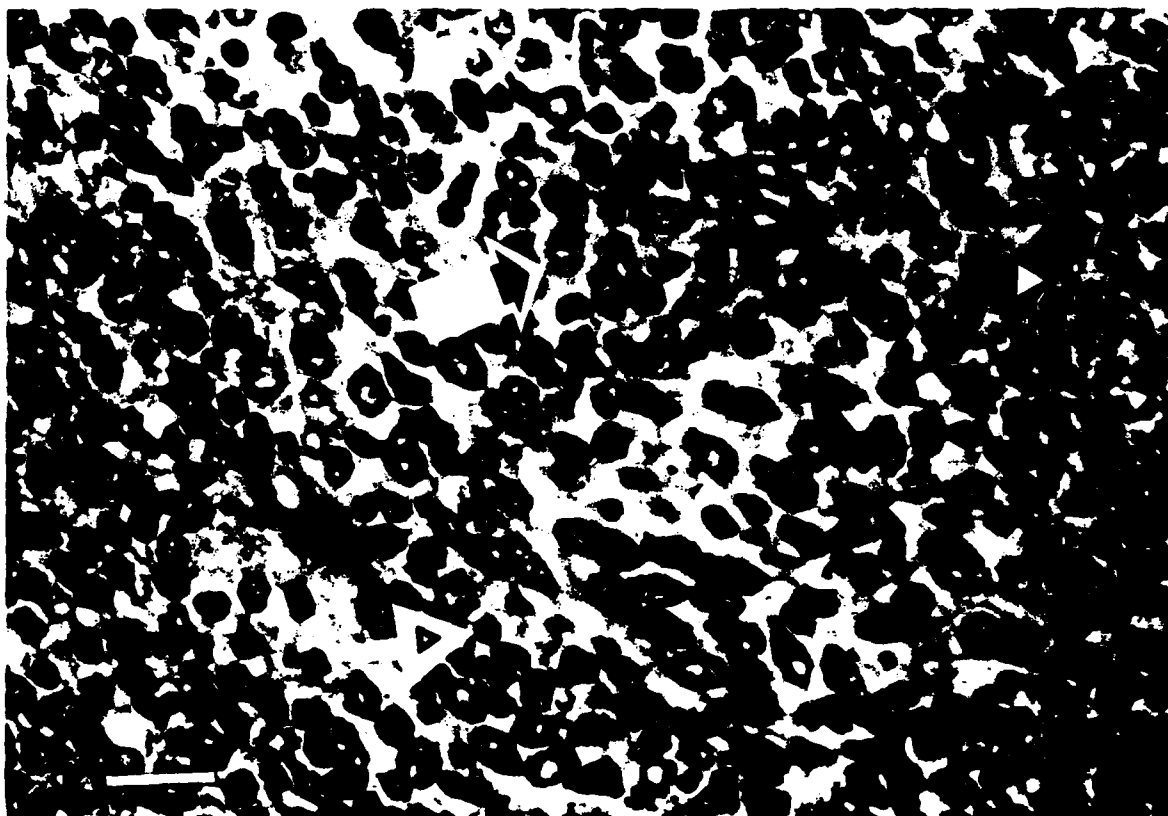

END

FILMED

7-85

DTIC